(2018) 8:20

BRIEF REPORT





Atypical white dot syndrome with choriocapillaris ischemia in a patient with latent tuberculosis

Sana Khochtali, Nesrine Abroug, Imen Ksiaa, Sourour Zina, Sonia Attia and Moncef Khairallah*

Abstract

Background: White dot syndromes (WDS) are a group of idiopathic multifocal inflammatory conditions that can be recognized and distinguished by lesion morphology, other specific clinical features, imaging findings, and disease course. Our purpose is to describe an atypical case of WDS with choriocapillaris ischemia shown by multimodal imaging including swept-source OCT angiography (OCTA) in a 30-year-old woman with latent tuberculosis.

Findings: At presentation, visual acuity in the left eye was 20/500. Clinical findings included macular granularity, diffuse outer retinal discoloration with satellite yellow-white dots, and disc margin blurring. Fluorescein angiography showed early confluent areas of choroidal hypofluorescence and late perifoveal punctate hyperfluorescence. There was choroidal hypofluorescence in a geographic configuration throughout the indocyanine green angiography sequence. OCTA showed confluent geographic areas of loss of signal in the choriocapillaris. Work-up revealed latent tuberculosis. The patient received corticosteroids and prophylactic anti-tubercular treatment. Nine months later, visual acuity had improved to 20/20, and there were some residual retinal pigment epithelium changes.

Conclusion: Atypical WDS associated with choriocapillaris hypoperfusion may show features of multiple evanescent white dot syndrome and acute posterior multifocal placoid pigment epitheliopathy melting together.

Keywords: Fluorescein angiography, Indocyanine green angiography, Optical coherence tomography angiography, White dot syndrome

Introduction

The white dot syndromes (WDS) are a group of idiopathic multifocal inflammatory conditions involving the outer retina, retinal pigment epithelium (RPE), and/or choroid, usually occurring in young adults. They include multiple evanescent white dot syndrome (MEWDS), acute posterior multifocal placoid pigment epitheliopathy (APMPPE), serpiginous choroiditis, multifocal choroiditis/punctate inner choroidopathy/presumed ocular histoplasmosis syndrome, and others. These entities can be recognized and distinguished by lesion morphology, other specific clinical features, imaging findings, and disease course. There are however reports of WDS with atypical manifestations or overlapping clinical features [1].

* Correspondence: moncef.khairallah@yahoo.fr

Department of Ophthalmology, Fattouma Bourguiba University Hospital, Faculty of Medicine, University of Monastir, Monastir, Tunisia

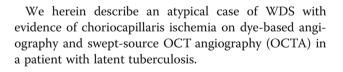

Case report

A 30-year-old woman was referred to our department with a 2-week history of sudden vision loss in the left eye. Her medical history was notable for fever and general malaise 2 weeks earlier. On examination, her best-corrected visual acuity was 20/20 in the right eye and 20/500 in the left eye. Pupils were equally round and reactive to light with no relative afferent pupillary defect. Results of anterior segment examination were unremarkable, and there were no vitreous cells in either eye.

Dilated fundus examination of the left eye showed foveal granularity surrounded by diffuse deep yellow-white retinal discoloration with satellite slightly indistinct, multifocal deep



© The Author(s). 2018 **Open Access** This article is distributed under the terms of the Creative Commons Attribution 4.0 International License (http://creativecommons.org/licenses/by/4.0/), which permits unrestricted use, distribution, and reproduction in any medium, provided you give appropriate credit to the original author(s) and the source, provide a link to the Creative Commons license, and indicate if changes were made.

Khochtali et al. Journal of Ophthalmic Inflammation and Infection

yellow-white dots. There also were blurred disc margins with peripapillary whitening (Fig. 1a). The fundus of the right eye was unremarkable. Fundus autofluorescence (FAF) imaging of the left eye revealed multiple, coalescent, punctate hyperautofluorescent lesions associated with focal small hypoautofluorescent areas (Fig. 1b). Fluorescein angiography (FA) showed early confluent patchy areas of choroidal hypofluorescence and late punctate hyperfluorescence with a "wreath-like" configuration around the fovea and optic disc leakage (Fig. 1c, d). Indocyanine green angiography (ICGA) showed in the early and intermediate phase well-demarcated geographic areas of choroidal hypofluorescence in the posterior pole extending beyond the clinical limits of the yellowish retinal lesions that became more visible and more confluent in the late phase. Large choroidal vessels were visualized within these hypofluorescent areas, excluding any masking effect. There also were associated peripapillary hypofluorescence and optic disc staining indicating severe inflammation (Fig. 1e, f). Swept-source OCT (SS OCT) showed outer retinal layer changes including disruption of the ellipsoid zone, irregularities of the RPE, and accumulations of hyperreflective material resting on the RPE and extending anteriorly through the interdigitation zone, ellipsoid zone, and outer nuclear layer toward the inner retina. SS OCT also showed hyperreflective dots in the inner choroid and choroidal thickening (subfoveal choroidal thickness of 370 µm in the left eye vs 250 µm in the fellow unaffected eye) (Fig. 1g). Swept-source OCTA (DRI OCT Triton plus; Topcon) showed confluent extensive geographic areas of loss of signal in the choriocapillaris that colocalized with the ICGA hypofluorescent areas, highly suggesting a choriocapillaris ischemia (Fig. 1h). All imaging findings in the right eye were unremarkable.

Results of physical examination were normal. Laboratory tests, including a complete blood count, chemistry panel, serological test for syphilis, C-reactive protein, and erythrocyte sedimentation rate, were performed, all of which were within normal limits or negative. A chest X-ray was also unremarkable. Tuberculin skin test showed a 20-mm induration, and the result of QuantiFERON-TB Gold test was positive.

The patient received oral prednisone initiated with a dose of 1 mg/kg/day and then progressively tapered. The patient was also given isoniazid 300 mg/day and rifampin 600 mg/day for 3 months to treat latent tuberculosis.

Nine months after initial presentation, visual acuity had improved to 20/20. The white retinal dots had completely resolved, leaving some areas of RPE depigmentation on FAF, FA, and ICGA (Fig. 2a–d). SS OCT showed complete resolution of abnormal findings with a recovery of a quite normal outer retinal and choroidal aspect (Fig. 2e). OCTA demonstrated markedly improved flow deficits of the choriocapillaris (Fig. 2f). The ocular findings remained unchanged over a further follow-up period of 12 months.

Discussion

(2018) 8:20

This young female presented with a complaint of unilateral acute central visual loss preceded by the onset of flu-like illness 2 weeks earlier. Clinical features exhibited by the patient including macular granularity, multiple deep white dots, and blurred optic disc margins in the absence of associated vitritis were consistent with a diagnosis of MEWDS [2, 3]. There also was a perifoveal diffuse outer retinal discoloration. Similar large circumpapillary, central, or peripheral geographic areas of retinal discoloration have been previously reported as a rare manifestation of MEWDS [2, 4, 5]. Such large geographic lesions probably represent a confluence of more typical MEWDS lesions, indicating a more severe disease, leading to severe loss of visual acuity in case of macular involvement, as seen in our patient [4, 6].

Our patient exhibited typical SS OCT changes of MEWDS including the disruption of the ellipsoid zone, and accumulation of hyperreflective material of variable size and shape, resting on the RPE and extending inward through the interdigitation zone, ellipsoid zone, and outer nuclear layer toward the inner retina, as well as choroidal hyperreflective dots and thickening [7, 8]. However, early extensive choroidal hypofluorescence in the macular area on FA and large macular hypofluorescence beginning from the early-phase of the ICGA highly suggesting choriocapillaris ischemia are unusual in patients with MEWDS [3, 9]. Extensive confluent macular areas of flow deficit in the choriocapillaris on swept-source OCTA in our patient are not consistent with data from a recent study that revealed a completely normal choriocapillaris flow on OCTA in all patients with MEWDS [10]. The rapid resolution of all acute clinical and imaging findings, with restoration of outer retinal layers on SS OCT and complete vision recovery are consistent with MEWDS in our patient. There however were residual small areas of RPE atrophy, a previously described finding in MEWDS, particularly in more severe disease [3, 7].

Other differentials that may be considered in our patient mainly include acute posterior multifocal placoid pigment epitheliopathy (APMPPE). Confluent deep plaques of yellow-white discoloration of the fundus may be seen in APMPPE. However, unlike the present case, lesions are typically more distinct, not associated with macular granularity and bilateral. The geographic hypofluorescent area present from the early to the late ICGA phase and early hypofluorescence on FA are also compatible with the diagnosis of APMPPE in our patient. In fact, initial hypofluorescence on ICGA and FA is due to the lack of choriocapillaris perfusion in typical cases of APMPPE. In our patient, the very extensive FA and

b a d С Ξ aphy (Choriocapilla Fig. 1 (See legend on next page.)

(See figure on previous page.)

Fig. 1 Multimodal imaging findings at presentation. **a** Fundus photograph of the left eye at presentation shows foveal granularity surrounded by diffuse retinal discoloration with satellite slightly indistinct, multifocal deep yellow-white dots. There also were blurred disc margins with peripapillary whitening. **b** Fundus autofluorescence of the left eye at presentation shows multiple, coalescent, punctate hyperautofluorescent lesions associated with focal small hypoautofluorescent areas. **c** Early-phase fluorescein angiogram of the left eye at presentation shows patchy areas of choroidal hypofluorescence in a geographic configuration. **d** Late-phase fluorescein angiogram demonstrates punctate hyperfluorescence with a "wreath-like" configuration around the fovea and optic disc leakage. **e** Early-phase indocyanine green angiogram of the left eye at presentation shows well-demarcated geographic areas of choroidal hypofluorescence that extend beyond the clinical limits of the yellowish retinal lesions, with large choroidal vessels visible within these hypofluorescence areas. This is highly suggestive of choriocapillaris ischemia and allows excluding a masking effect. **f** Late-phase indocyanine green angiogram shows persistent hypofluorescence in the posterior pole, with associated peripapillary hypofluorescence and optic disc staining. **g** Swept-source OCT image of the left eye at presentation shows disruption of the ellipsoid zone, accumulations of a hyperreflective material over the RPE (arrows), and hyperreflective dots in the inner choroid (subfoveal choroidal thickness = 370 μm). **h** Swept-source OCT angiogram of the choriocapillaris reveals confluent extensive geographic areas of loss of signal that colocalize with the ICGA hypofluorescent areas with associated projection artifact from retinal vessels

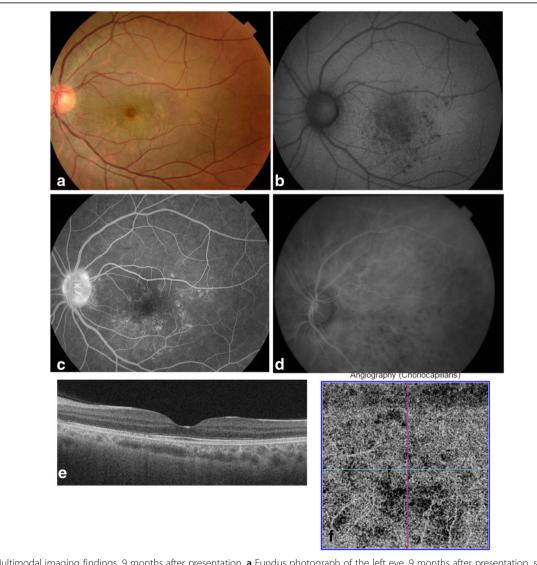

Fig. 2 Multimodal imaging findings, 9 months after presentation. **a** Fundus photograph of the left eye, 9 months after presentation, shows some areas of RPE depigmentation. **b** Fundus autofluorescence image shows residual punctate areas of hypoautofluorescence. **c** Late-phase fluorescein angiogram demonstrates residual RPE changes. **d** Mid-phase indocyanine green angiogram shows small areas of hypofluorescence corresponding to residual scars on fluorescein angiography. **e** Swept-source OCT image of the left eye, 9 months after presentation, shows resolution of abnormal findings with recovery of a quite normal outer retinal and choroidal aspect (subfoveal choroidal thickness at 200 μm). **f** Swept-source OCT angiogram of the choriocapillaris reveals markedly improved areas of flow deficit

ICGA hypofluorescence reflects the severity of choriocapillaris inflammation and ischemia. However, in APMPPE, there is typically a pronounced placoid hyperfluorescence in the late FA phase corresponding to the areas of hypofluorescence in the early FA, which was not observed in our patient [11]. Disruption of the outer retina and choroidal thickening on OCT, and areas of flow deficit on OCTA as evidenced in the present case have already been described as possible findings in APMPPE [12, 13]. But, the residual scars are typically more marked on FAF and FA in patients with APMPPE as compared to the reported case [11].

Of the battery of tests performed in our patient, tuberculin skin test showed a 20-mm induration and QuantiFERON-TB Gold test was positive. Active tuberculous posterior uveitis is a remote possibility in the present case. Posterior segment manifestations of tuberculosis mainly include vitritis, retinal vasculitis, optic neuritis, choroidal tubercles, serpiginous-like choroiditis, and choroidal tuberculoma. Serpiginous-like choroiditis also called multifocal serpiginoid choroiditis may simulate APMPPE. It usually presents as multifocal lesions showing a wave-like progression and/or a plaque-like choroiditis with amoeboid spread. It is usually associated with vitritis and is typically characterized by the coexistence in the same patient of active and healed chroidal lesions [14, 15]. None of the clinical features in our patient was consistent with serpiginous-like choroiditis. Ocular manisfestations were considered to be associated with but not related to latent tuberculosis, and the patient was given only prophylactic anti-tubercular treatment and not a full anti-tubercular regimen. The persistence of only mild residual retinal pigment epithelial changes and good visual outcome in this case further argue against serpiginous-like choroiditis [14, 15].

In summary, this case describes an atypical WDS associated with choriocapillaris hypoperfusion, confirmed by FA, ICGA, and swept-source OCTA. Signs of MEWDS overlap with manifestations of APMPPE in association with latent tuberculosis in the same patient. This case shows an intermediary severity between a typical MEWDS at one end of the spectrum and a typical APMPPE at the other end. Both WDS may represent the spectrum of the same disease involving the choriocapillaris, with different degrees of severity.

Abbreviations

APMPPE: Acute posterior multifocal placoid pigment epitheliopathy; FA: Fluorescein angiography; FAF: Fundus autofluorescence; ICGA: Indocyanine green angiography; MEWDS: Multiple evanescent white dot syndrome; OCT: Optical coherence tomography; OCTA: Optical coherence tomography angiography; RPE: Retinal pigment epithelium; SS OCT: Swept-source OCT; WDS: White dot syndrome

Acknowledgements

This work has been supported by the Ministry of Higher Education and Research of Tunisia.

Funding

None to disclose.

Availability of data and materials

Please contact authors for data requests.

Authors' contributions

SK, SZ, and MK carried out the writing of the manuscript. NA, SZ, and MK participated in the collection and interpretation of data. IK and SA carried out critical revision and correction of the manuscript. All authors read and approved the final manuscript.

Ethics approval and consent to participate

This case report adheres to the guidelines and principles by the Declaration of Helsinki. It was approved by the ethics committee of our institution.

Consent for publication

Not applicable

Competing interests

The authors declare that they have no competing interests.

Publisher's Note

Springer Nature remains neutral with regard to jurisdictional claims in published maps and institutional affiliations.

Received: 24 September 2018 Accepted: 24 October 2018 Published online: 03 November 2018

References

- Dunn JP (2016) Imaging in the white dot syndromes. Int Ophthalmol Clin 56(4):175–201
- Jampol LM, Sieving PA, Pugh D, Fishman GA, Gilbert H (1984) Multiple evanescent white dot syndrome. I. Clinical findings. Arch Ophthalmol 102: 671–674
- Herbort CP (2016) Multiple evanescent white dot syndrome (MEWDS). In: Zierhut M et al (eds) Intraocular Inflammation. © Springer-Verlag Berlin Heidelberg. https://doi.org/10.1007/978-3-540-75387-2_91
- Khurana RN, Albini T, Dea MK, Rao NA, Lim JI (2005) Atypical presentation of multiple evanescent white dot syndrome involving granular lesions of varying size. Am J Ophthalmol 139(5):935–937
- Luttrull JK, Marmor MF, Nanda M (1999) Progressive confluent circumpapillary multiple evanescent white-dot syndrome. Am J Ophthalmol 128(3):378–380
- Barile GR, Harmon SA (2017) Multiple evanescent white dot syndrome with central visual loss. Retin Cases Brief Rep 11 Suppl 1:S219–S225
- Tavallali A, Yannuzzi LA (2017) MEWDS, common cold of the retina. J Ophthalmic Vis Res 12(2):132–134
- Fiore T, laccheri B, Cerquaglia A, Lupidi M, Torroni G, Fruttini D, Cagini C (2018) Outer retinal and choroidal evaluation in multiple evanescent white dot syndrome (MEWDS): an enhanced depth imaging optical coherence tomography study. Ocul Immunol Inflamm 26(3):428–434
- Gaudric A, Mrejen S (2017) Why the dots are black only in the late phase of the indocyanine green angiography in multiple evanescent white dot syndrome. Retin Cases Brief Rep 11 Suppl 1:S81–S85
- Pichi F, Srvivastava SK, Chexal S et al (2016) En face optical coherence tomography and optical coherence tomography angiography of multiple evanescent white dot syndrome: new insights into pathogenesis. Retina 36(Suppl 1):S178–S188
- Herbort CP, Mantovani A (2016) Acute posterior multifocal placoid pigment epitheliopathy (APMPPE). In: Zierhut M et al (eds) Intraocular Inflammation. © Springer-Verlag Berlin Heidelberg. https://doi.org/10. 1007/978-3-540-75387-2 79
- Maggio E, Alfano A, Polito A, Pertile G (2018) Choroidal perfusion abnormalities associated with acute posterior multifocal placoid pigment epitheliopathy: a case report. BMC Ophthalmol 18(1):87. https://doi.org/10. 1186/s12886-018-0756-8.
- Burke TR, Chu CJ, Salvatore S, Bailey C, Dick AD, Lee RWJ, Ross AH, Carreño E, Medscape (2017) Application of OCT-angiography to characterise the evolution of chorioretinal lesions in acute posterior multifocal placoid pigment epitheliopathy. Eye (Lond) 31(10):1399–1408

- Gupta V, Shoughy SS, Mahajan S, Khairallah M, Rosenbaum JT, Curi A, Tabbara KF (2015) Clinics of ocular tuberculosis. Ocul Immunol Inflamm 23(1):14–24
- Khochtali S, Gargouri S, Abroug N, Ksiaa I, Attia S, Sellami D, Feki J, Khairallah M (2015) The spectrum of presumed tubercular uveitis in Tunisia, North Africa. Int Ophthalmol 35(5):663–671

Submit your manuscript to a SpringerOpen[⊗] journal and benefit from:

- ► Convenient online submission
- ► Rigorous peer review
- ► Open access: articles freely available online
- ► High visibility within the field
- ► Retaining the copyright to your article

Submit your next manuscript at ► springeropen.com