ORIGINAL RESEARCH

Nocardia scleritis—clinical presentation and management: a report of three cases and review of literature

Srikant Kumar Sahu · Savitri Sharma · Sujata Das

Received: 28 May 2011 / Accepted: 22 September 2011 / Published online: 8 October 2011 © The Author(s) 2011. This article is published with open access at SpringerLink.com

Abstract

Aim This study aims to describe the clinical features and management of *Nocardia* scleritis.

Methods The authors retrospectively reviewed medical charts of three patients with microbiologically proven *Nocardia* scleritis and reviewed literature.

Results All the patients presented with areas of well-demarcated, circumscribed abscess. No specific clinical feature could be attributed to the causative organism. Nocardia was identified by smear and culture from the scleral exudates. The medical management was based on the antibiotic sensitivity. Surgical exploration of the suppurated area along with the healthy margins was done on all patients. Two patients required multiple explorations. All three patients resolved with a good visual and tectonic outcome. The literature review also suggests a good outcome with prolonged medical management though the preferred antibiotic has changed over the years.

Conclusion Though the prevalence of a disease like Nocardia scleritis is low, the results suggest that specific diagnosis and appropriate management can lead to a good outcome.

Keywords Scleritis · Nocardia · Amikacin

S. K. Sahu (☑) · S. Das Cornea and Anterior segment Services, Proff Brien Holden Eye Research Center, L V Prasad Eye Institute, Bhubaneswar, Patia, Bhubaneswar, Orissa 751024, India e-mail: srikant sahu1@yahoo.co.in

S. Sharma Ocular Microbiology service, Proff Brien Holden Eye Research Center, L V Prasad Eye Institute, Bhubaneswar, Patia, Bhubaneswar, Orissa, India

Introduction

Isolated *Nocardia* scleritis is rare, and usually occurs due to an extension of corneal infection involving the limbus [1]. The available literature is mostly a collection of case reports [2–11]. It is difficult to diagnose due to its rarity. A delay in diagnosis and specific treatment can lead to potential sight-threatening complications. Intraocular extension of Nocardial scleritis has been reported [10]. Although there are several reports on *Nocardia* keratitis and sclerokeratitis in the literature (Pubmed), there are few published data on isolated *Nocardia* scleritis [12, 13]. We report the clinical presentation and management of three cases of isolated scleritis due to *Nocardia* spp. We have also reviewed all the cases published till date.

Case 1

A 65-year-old man complained of a white mass on the lower conjunctiva that had formed since 2 months associated with pain and redness in the right eye. His right eye vision was 20/ 100. He was receiving topical gatifloxacin eye drop four times per day, tobramycin eye drop every hour, and oral analgesic twice daily. On examination the lower fornix had localized circumscribed area of scleral abscess with engorged episcleral and conjunctival vessel around it. Smear and culture revealed Nocardia species, sensitive to amikacin (Table 1). The patient was initiated on topical amikacin 2.5% every half hour and oral trimethoprim (160 mg)-sulfhamethoxazole (800 mg), twice daily. The abscess persisted despite treatment with culture adjusted antibiotics for 6 weeks. Hence we explored the sclera to express out purulent material. Postoperatively topical gatifloxacin every hour was added to previous treatment. The lesion persisted for the next 3 weeks and hence the abscess was again re-explored. Apart from the



Table	1 Clinical summ	ıary, managen	nent, and outc	ome of	Table 1 Clinical summary, management, and outcome of all reported cases of isilated Nocardia scleritis	lated Nocardia s	cleritis				
SI no.	Author	Eye	Age	Sex	Predisposing factor	Duration of symptoms	Presenting VA	Final VA	Treatment—medical	Treatment—surgical	Outcome
_	Kattan [3]	OD	63	দ	Scleral buckle,	2 weeks	1/200	NA	Topical and TMP-SMX (iv)	Eviseration	Eviseration
7	King [5]	OD	77	×	Scienal buckle, cataract surgery	14 weeks	20/60	20/40	Topical 10% sulphacetamide,	Buckle removal	Resolved
В	Brooks [4]	SO	06	ī	Cataract surgery	5 weeks	20/80	NA	Topical amikacin, topical and oral	Surgical debridement, scleral patch graft	Resolved
4	Basti [2]	OD	58	Σ	Injury with vegetable material steroids	1 month	20/200	20/40	Cefazolin (systemic	Nil	Resolved
Ś	Knox [8]	SO	83	Z	Explantation of exposed buckle, steroids	NA	20/100	20/60	Topical amikacin 2.5%, TMP-SMX 160/800	Nii	Resolved
9	Choudhry [10]	SO	54	\mathbb{Z}	Steroids	7 Weeks	20/30	NA	Cefazolin (systemic and topical), TMP-SMX 160/800,	Surgical debridement	Worsened and lost to follow up
7	Das [9]	so	40	Ľι	Mud splash, steroids	7 weeks	20/20	20/20	Toyle Supprocedante Topical TMP-SMX 160/800, amikacin 2.5%, amoxycillin/ clavulanate (800/	Nil	Resolved
∞	Seth [6]	QO	08	ſΞ	Subtenon steroid	3 months	20/400	CF 1 m	Topical trimetho prim/polymixin B, minocycline	Scleral exploration and biopsy and bovine pericardium	Resolved
6	Jain [11]	OD-2 OS-1	60.66±7.36	M-3	Scleral buckle—n=2	1–2 months	20/125–20/400	20/80–20/400	Top ing day Topical amikacin— all cases, TMP- SMX 160/800—	Debridement $n=1$	Resolved—all
10	DeCroos [12]	OD-8 OS-3	56.8±13	M-11	Injury with organic material— $n=5$ Scleral buckle— $n=1$ PPV— $n=1$	30.4±16.8 days	Mean BCVA— 20/502	Mean BCVA— 20/399	Topical amikacin/ ciprofloxacin/ cefazolin—n=11 Systemic amikacin—n=3	Surgical debridement— $n=8$; conjunctival excision— $n=2$; tissue adhesive— $n=1$	Resolved
11	Maruo [13]	SO	78	\mathbb{Z}	Cataract surgery	2 months	20/30	20/16	Topical tobramycin, moxifloxacin, oral TMP-SMX	Debridement	Resolved

OD right eye, OS left eye, NA not available, VA visual acuity, TMP-SMX trimethoprim 160-800, PPV pars plana vitrectomy



infected area a thorough cleaning of healthy margin was done looking specifically at any extension to the surrounding area. Postoperatively we continued the same medications. Systemic antibiotic were continued for 2 months. At fourth month of treatment his vision was 20/60 and there was granulation tissue at the lesion site. A slit lamp examination revealed that he had nuclear sclerosis.

Case 2

A 50-year-old lady with history of injury to the right eye with some plant material 2 1/2 months ago developed pain, redness and watering. She was on topical levofloxacin and lubricant. Her vision was 20/30 in right eye and 20/20 in left eye. The right eye showed a well-localized, circumscribed abscess and a scleral ulcer discharging purulent material in the inferior bulbar conjunctival area (Fig. 1a). The abscess was drained and the surrounding necrotic tissue was removed. Smear and culture of the exudates were positive for Nocardia species (Fig. 1b). Topical amikacin 2.5% every hour, ciprofloxacin 0.3% every hour, homatropine twice daily, and oral ciprofloxacin 500 mg twice daily was given. After 3 weeks of treatment there was no area of scleral suppuration or ulcer, conjunctiva was mildly congested, and there was an area of uveal show (Fig. 1c) under the conjunctiva. A donor scleral patch graft with amniotic membrane graft over it was done. Postoperatively we advised topical prednisolone acetate eight times a day, ciprofloxacin 0.3% every hour, and oral ciprofloxacin 500 two times a day. The systemic medication was discontinued after a week, topical corticosteroids were tapered, and antibiotic was corrected visual acuity was 20/20 with a healthy graft.

continued for 2 months. Four months postoperatively her best

Case 3

A 55-year-old lady presented with a history of pain and redness in the left eye for 2 months. She was on oral prednisolone (1 mg/kg body weight), and topical chloramphenicol-dexamethasone for the last 2 months. Her vision in the left eye was 20/200. Slit lamp examination of the left eye showed a circumscribed abscess in the superior bulbar area and cataract. Scleral exudates showed thin acid fast branching filaments under microscope and culture revealed Nocardia asteroides (identified based on biochemical tests). She was initiated on topical amikacin 2.5% and ciprofloxacin 0.3% every hour and oral ciprofloxacin 500 mg twice daily. The sclera was explored twice because of recurrence in the inferotemporal quadrant. Postoperatively she was advised topical amikacin 2.5% and gatifloxacin 0.3% every hour along with systemic gatifloxacin 400 mg once daily. At 3 months follow-up the corrected visual acuity at 20/50; there was cataract, though the sclera was thinned and there was uveal show.

Surgical technique

The conjunctiva overlying the suppurated area was excised. The suppurated material along with necrotic sclera was removed. These were sent for a microbiology evaluation. Care was taken to clean the margin as far as possible to obtain a healthy sclera. The base and margin were irrigated

Fig. 1 Patient no. 2. a Slit lamp picture showing an area of circumscribed scleral abscess. A scleral ulcer is situated inferior to the abscess. b Scleral scraping showing thin, branching, acid fast filaments (arrow) suggestive of Nocardia species (Kinyoun's acid fast stain using 1% H₂SO₄, ×1,000). c Three weeks after treatment decipitating uveal show. d Healthy and vascularized graft 4 months after scleral patch graft

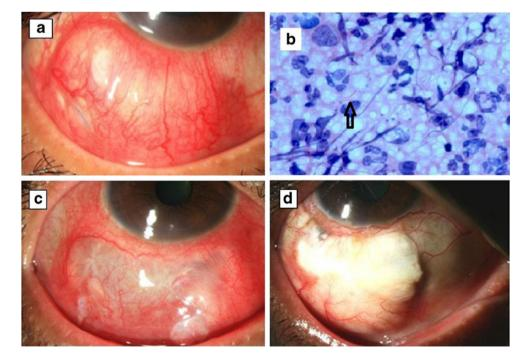



Table 2 In vitro antibiotic susceptibility (by Kirby Bauer disk diffusion technique)

	Amikacin	Cefazolin	Chloramphenicol	Ciprofloxacin	Gatifloxacin	Ofloxacin	Vancomycin
Case 1	+	+	+	+	+	ND	ND
Case2	+	_	_	+	+	+	_
Case 3	+	_	+	-	+	_	+

⁺ sensitive, - resistant, ND not done

thoroughly. Postoperatively subconjunctival amikacin was injected to the surrounding conjunctiva. At the end of surgery the conjunctiva was not closed. This helps in the penetration of the topical medication

Microbiology evaluation

The scleral scrapings/exudates were subjected to microscopic examination (Gram stain, modified Zeihl Neelsen stain using 1% H₂SO₄) and culture on sheep blood agar, chocolate agar, brain heart infusion broth, thioglycollate broth, and Sabouraud dextrose agar. Microscopic examination of the scleral exudates showed acid fast thin, beaded, branching filaments in all patients. In all cases, slow growing, chalky white dry colonies grew on blood and chocolate agar. Based on biochemical tests such as urease production, hydrolysis of casein, xanthine, tyrosin, and growth in gelatine, one of the isolates was identified as *N. asteroids*. (The susceptibility of the isolates was tested on Muller Hinton blood agar by disk diffusion method).

Discussion

Isolated Nocardia scleritis is rare and usually occurs as an extension of corneal infection involving the limbus [1]. A clinical summary of all cases reported to date has been compiled in Table 2. The common predisposing factors were surgery and injury (scleral buckle—5, injury—7). Clinical features of Nocardia keratitis like patchy infiltrate, wreath-like pattern has been described [14]. No such clinical feature which is pathognomonic of any causative organism has been described in cases of scleritis. Sixteen of the 23 published cases had a history of injury or surgery which can lead to a compromised ocular surface. Two of three patients did not have any history of trauma or surgery, though one patient (no. 1) was an agriculturist by profession and trivial trauma is expected. With no specific clinical feature and history only a microbiological evaluation could lead us to a specific diagnosis.

The lesions in 17 out of 23 patients had resolved with treatment. Topical amikacin 2.5%, TMP-SMX, cefazolin, sulphacetamide10%, and systemic TMP-SMX were the

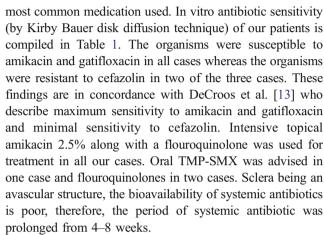

Out of 21 of the published cases who recovered, 17 needed surgical intervention. In the series described by DeCroos et al. [12], four of the 11 required multiple interventions. All three of our patients were debrided and exudative materials were removed till healthy sclera was seen. Patients no. 1 and no. 3 were explored multiple times. This can be explained by the presence of tunnel lesion as described by Lin et al. [15] and Raber et al. [16] in patients with infectious scleritis. These lesions extend only into the deep layers of sclera with the superficial sclera and conjunctiva being infection free. Thus even after good cleaning of margins the infection tends to recur. One patient required a scleral patch graft after the primary lesion had resolved as there was a large area of uveal show.

Cataract was the cause of decreased vision in two of our patients. Uveitis, choroidal detachment, and intraocular spread of organism are other complications described in the literature [3, 12].

In conclusion, a complete microbiological workup leads to an early and specific diagnosis. Along with intensive, prolonged topical and systemic medication; surgical debridement of the necrotic material is necessary for complete resolution of the disease.

Authors acknowledge the help of Ms Sarika Jain Antony and Dr Taraprasad Das for professional English editing of this manuscript.

Support Hyderabad Eye Research Foundation, Proff Brien Holden Eye Research Center.



Financial disclosure None.

Open Access This article is distributed under the terms of the Creative Commons Attribution License which permits any use, distribution and reproduction in any medium, provided the original author(s) and source are credited.

References

- Sridhar MS, Gopinathan U, Garg P, Sharma S, Rao GN (2001) Ocular nocardia infections with special emphasis on the cornea. Surv Ophthalmol 45(5):361–378
- Basti S, Gopinathan U, Gupta S (1994) Nocardial necrotizing scleritis after trauma. Cornea 13:274–275
- Katten HM, Pflugfelder SC (1990) Nocardia scleritis. Am J Ophthalmol 110:446–447
- Brooks JGJ, Mills RAD, Coster DJ (1992) Nocardial scleritis. Am J Ophthalmol 114:371–372
- King LP, Furlong WB, Gilbert WS, Levy C (1991) Nocardia asteroids infection following scleral buckling. Ophthalmic Surg 22:150–152
- Seth RK, Gaudio PA (2008) Nocardia asteroides necrotizing scleritis associated with subtenon triamcinolone acetonide injection. Ocul Immunol Inflamm 16(4):139–140
- Hasio CH, Chen JJ, Huang SC, Ma HK, Chen PY, Tsai RJ (1998) Intrascleral dissemination of infectious scleritis following pterygium excision. Br J Ophthalmol 82(1):29–34

- 8. Knox CM, Whitcher JP, Cevellos V, Margolis TP, Irvine AR (1997) Nocardia scleritis. Am J Ophthalmol 123:713–714
- Das S, Saunders M, Cheng AC, Whiting M (2007) Nodular nonnecrotising anterior scleritis due to Nocardia nova infection. Eye 21(2):276–278
- Choudhry S, Rao SK, Biswas J, Madhavan HN (2000) Necrotizing nocardial scleritis with intraocular extension: a case report. Cornea 19 (2):246–248
- Maruo H, Shiraishi A, Hara Y, Maruo Y, Ohashi Y (2011) Necrotizing nocardial scleritis successfully treated with surgical debridement and topical polyvinyl alcohol iodine and antibiotics. J Ocul Pharmacol Ther 27(4):415–418
- 12. Jain V, Garg P, Sharma S (2009) Microbial scleritis—experience from a developing country. Eye 23(2):255–261
- DeCroos FC, Garg P, Reddy AK, Sharma A, Krishnaiah S, Mungale M, Mruthyunjaya P, Hyderabad Endophthalmitis Research Group (2011) Optimizing diagnosis and management of nocardia keratitis, scleritis, and endophthalmitis: 11-year microbial and clinical overview. Ophthalmology 118(6):1193– 1200
- Lalitha P, Tiwari M, Prajna NV, Gilpin C, Prakash K, Srinivasan M (2007) Nocardia keratitis: species, drug sensitivities, and clinical correlation. Cornea 26(3):255–259
- Lin CP, Shih MH, Tsai MC (1997) Clinical experiences of infectious scleral ulceration: a complication of pterygium operation. Br J Ophthalmol 81(11):980–983
- Raber IM, Laibson PR, Kurz GH, Bernardino VB (1981)
 Pseudomonas corneoscleral ulcers. Am J Ophthalmol 92(3): 353–362

